

Multiple pulmonary nodules presenting a difficult diagnostic challenge

Martina Turrin¹, Mariaenrica Tinè¹, Umberto Semenzato¹, Manuel Cosio², Marina Saetta¹, Kim Lokar Oliani²

¹Department of Cardio-Thoraco-Vascular Sciences and Public Health, University of Padua, Italy; ²Meakins-Christie Laboratories and Respiratory Division, McGill University, Montreal, Canada

Abstract

We describe the case of a 56 years-old man with a subacute onset of symptoms mimicking a granulomatosis with polyangiitis. He was admitted to our hospital with acute respiratory failure requiring oxygen therapy, fever and crusted rhinitis. Despite initial improvement in radiological and clinical features with a steroids therapy, his condition worsened rapidly and he was re admitted to our department with ARDS. Despite antibiotic, antiviral and anti-

Correspondence: Martina Turrin, Department of Cardio-Thoraco-Vascular Sciences and Public Health, University of Padua, Via Giustiniani 3, 35128 Padova, Italy.

E-mail: martinaturrin@gmail.com

Key words: Granulomatosis with polyangiitis; anaplastic large cell lymphoma; pulmonary lymphomatoid granulomatosis.

Contributions: All the Authors made substantive intellectual contribution to conception or design of the work; acquisition, analysis or interpretation of data for the work; drafting the work or revising it critically for important intellectual content. All the authors have read and approved the final version of the manuscript and agreed to be accountable for all aspects of the work in ensuring that questions related to the accuracy or integrity of any part of the work are appropriately investigated and resolved.

Funding: None.

Conflict of interest: The Authors declare no conflict of interest.

Ethics approval and consent to participate: No ethical committee approval was required for this case report by the Department, because this article does not contain any studies with human participants or animals. Written informed consent was obtained.

Availability of data and materials: All data underlying the findings are fully available.

Received for publication: 17 June 2020. Accepted for publication: 28 July 2020.

©Copyright: the Author(s), 2020 Licensee PAGEPress, Italy

Monaldi Archives for Chest Disease 2020; 90:1459

doi: 10.4081/monaldi.2020.1459

This article is distributed under the terms of the Creative Commons Attribution Noncommercial License (by-nc 4.0) which permits any noncommercial use, distribution, and reproduction in any medium, provided the original author(s) and source are credited.

fungal therapy, an endotracheal intubation was necessary and ultimately the patient passed away. Only a histological examination on autopsy had shown the presence of a diffuse Anaplastic Large Cell Lymphoma (ALCL), a rare type of non-Hodgkin lymphoma (NHL) originated from mature post-thymic T cells. It represents 1–3% of NHL. Different subtypes have been described: Kinase (ALK)-negative ALCL, ALK-positive ALCL and breast implant-associated ALCL. ALK-negative ALCL affects mainly old males and has the worst prognosis.

Introduction

The presentation of this case emphasizes the difficult diagnostic challenge of a patient presenting with symptomatic multiple pulmonary nodules even when a well-structured diagnostic approach is available.

Case Report

A 56 years-old male carpenter presented at the local hospital complaining of progressive dyspnoea on exertion for 4 months and a one-month history of chest pain and high fever, especially at night. He was a 23 pack-years smoker and he suffered from celiac disease. The laboratory data showed normal haemoglobin and white cells count and a C-reactive protein of 64.53 mg/dl (normal range 0-6 mg/dl).

A chest and abdomen computed tomography (CT) with medium contrast was performed revealed multiple irregular necrotic bilateral nodulations, left hilar lymphadenopathy and left pleural effusion in the chest CT. Instead no abdominal lesions were evident. An electrocardiogram revealed atrial fibrillation. Bronchoscopy was not diagnostic and microbiologic and cytologic analyses of bronchial aspirate were negative for fungus and bacteria. Colonoscopy and gastroscopy were within normal limits. The patient was discharged from the suburban hospital with a diagnosis of suspected pneumonia and a pain-relieving therapy was prescribed.

Because of persistent chest pain, the patient two months later presented to our institution and was hospitalized for further evaluation. At admission he appeared distressed, febrile (38°C), and dyspnoeic. Physical examination revealed dullness to percussion in the basal part of left hemithorax and bilateral reduction of vesicular murmur. Percutaneous oxygen saturation (spO2) was 92% with 6 l/min supplemental oxygen. Blood gas analysis showed a respiratory alkalosis with a pH of 7.50, pCO2 31.5, pO2 65 mmHg and bicarbonate of 25 mmol/L, and alveolar-arte-





rial oxygen gradient of 45 mmhg. Laboratory data indicated a normal haemoglobin and a white cells count of 3.75 cell*10⁹/l (normal 4,40-11,00), a dimer-D of 919 ug/L (normal 0-300 ug/L), C-reactive protein (CRP) of 116 mg/dl (normal 0-6 mg/dl), lactic dehydrogenase of 883 U/L and normal liver enzymes. Chest X-ray showed hilar adenopathy and bilateral irregular nodules (Figure 1). Pulmonary function test revealed a moderate restriction (total lung capacity 57% predicted) and a CO diffusion capacity of 44% predicted.

Suspecting a septic process due to the presence of hyperpyrexia with 38°C peak, high CRP and procalcitonin, the patient underwent antibiotic therapy (piperacillin/tazobactam and levofloxacin) and hydration with resulting febrile reduction but no benefits on dyspnoea. Chest CT with pulmonary angiography excluded an ongoing pulmonary embolism and confirmed the presence of bilateral nodules (Figure 1), which were biopsied under CT guidance (Figure 2). Pathology revealed a chronic necrotizing inflammatory process, consistent with granulomatosis, PAS and Grocott staining did not reveal any fungal infection. The investigated markers of epithelial and lymphatic neoplasia and of melanoma turned out negative as well as the PCR assay for mycobacterium species. An endobronchial ultrasound

(EBUS) bronchoscopy confirmed mediastinal adenopathy, so transbronchial needle aspiration (TBNA) on subcarenal lymphnode was performed. Cytology showed small lymphocytes, hyperplastic epithelial cells (CD45+, MNF116-, TTF1-, CD56-, synaptophysin-, 10% Ki67) compatible with reactive lymph nodes. Specifically investigating signs/symptoms of granulomatoid disease, we found out that the patient presented a form of crusted rhinitis and his wife reported a probable diagnosis of polyangiitis in 2011. A rhinoscopy confirmed the rhinitis and autoantibodies dosage revealed high title of cytoplasmic antineutrophil cytoplasmic antibodies (C-ANCA title 1:160).

Based on the past history, clinical presentation and laboratory findings, a diagnosis of granulomatosis polyangiitis was considered and the patient was started on metilprednisolone 125 mg twice a day with significant clinical and radiological improvement. Because of the still unresolved diagnosis, a Video Assisted Thoracic Surgery (VATS) was scheduled but never carried out due to the rapid deterioration of patient's symptoms. In particular fever, dyspnoea and severe hypoxemia secondary due to a mixed *pneumocystis carinii*, *staphylococcus aureus* and influenza virus infection irresponsive to treatment, respiratory failure and hemodynamic instability worsened and the patient eventually died.

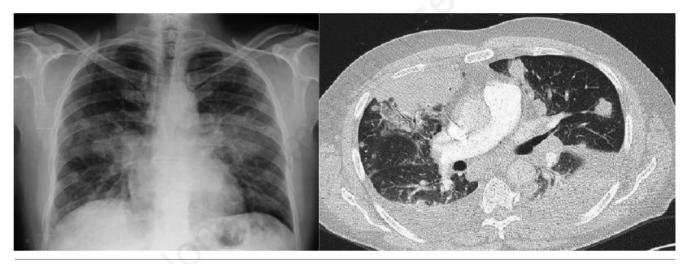

Figure 1. Diffuse lung opacities. Left: chest X-ray showing bilateral irregular nodules and hilar/mediastinal adenopathy. Right: chest CT showing an anterior right upper lobe mass, multiple nodules, aspects of consolidation and bilateral pleural effusion, more represented on the left side.

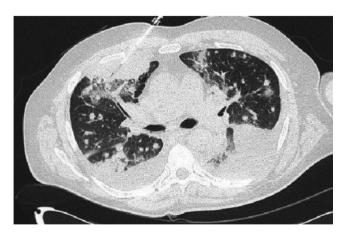

Figure 2. CT-guided transthoracic biopsy. The bioptic needle is sampling the right upper lobe lesion.





The post mortem examination revealed a diffuse monoclonal T cell infiltrate (immunohistochemistry: CD3+, CD30+, CD20-, CD56-, ALK1-, pan-cytokeratin (MNF116)-, CK7-, CK20-, TTF1-, chromogranin-, synaptophysin-) diagnostic for a high grade anaplastic large cell lymphoma (ACLC) with cardiac, pulmonary, splenic, hepatic, renal, pancreatic and gastric localization.

Discussion

Multiple pulmonary nodular lesions and/or masses with lung cavitations with hilar/mediastinal adenopathy need a careful and active differential diagnosis. Once infectious diseases are excluded, the main causes to be detected could be sarcoidosis, lymphoma, pulmonary lymphomatoid granulomatosis, Wegener's and other vasculitis, metastatic cancer/melanoma and less commonly primitive lung cancer (Table 1). In this case tissue samples obtained by CT scan guided lung biopsy and EBUS-TBNA were not diagnostic and the possibility of a solid neoplasia was not confirmed. The eventual diagnosis of granulomatosis with polyangiitis, was suggested by prior crusty rhinitis, Anti-Neutrophil Cytoplasmic Antibodies (ANCA) and the presence of necrotic nodular areas at lung CT. However, lack of microscopic haematuria and the typical small vessel angiitis, usually adjacent to major inflammatory lesions, lacked [1]. The occurrence of a rare form of lymphoproliferative disorder, specifically pulmonary lymphomatoid granulomatosis was suspected. This disease typically affects men between the ages of 30 and 50 and presents with poorly defined nodules throughout both lungs was suspected [2]. Lymphomatoid granulomatosis is associated in most cases with a Epstein-Barr virus (EBV)-associated B cells proliferation, but it may present a distinct form of T cell lymphoma, with no evidence of EBV infection [3]. Nonetheless, the diagnosis requires surgical biopsy, because transthoracic needle aspirate and transbronchial biopsy samples are too small for adequate evaluation of the classic triad of polymorphic lymphoid infiltrates, lymphatic transmural infiltration of vessels by lymphoid cells, and focal areas of necrosis [4]. Primary pulmonary

lymphomas are very rare accounting for only 3.6% of extranodal lymphomas, less than 1% of all NHL and less than 0.5% of all primary pulmonary malignant tumours [5] and are frequently misdiagnosed. In a recent report of 19 patients, most of these rare lung lymphomas were B-type and only 1 was an anaplastic large T-cell lymphoma [6].

Anaplastic Large Cell Lymphoma (ALCL), which affected our patient, is aggressive and rare forms of NHL [7] presenting with systemic symptoms as fever, night sweats, weight loss, rapidly progressive adenopathy, and early extranodal involvement (skin, liver, lung, bone) [8]. These lymphomas are classified according to the translocation of the *Anaplastic Lymphoma Kinase* (ALK) gene: ALK-positive forms affect children and young adults and have a better clinical outcome while ALK-negative tumours mainly affect older male patients [9]. Other variants are those associated to breast implants, characterized by good prognosis [10], and primary cutaneous ALCL. Recent studies showed that autoimmune disorders like celiac disease, as in this case, and psoriasis [11] may contribute to the risk of T-cell ALCL development suggesting chronic antigenic stimulation with local antigenic drive as a possible pathogenic mechanism ultimately leading to the development of lymphoma [12].

The diagnosis of primary systemic ALCL is best made by excisional tissue biopsy, most commonly a lymph node. At histology, large cells, often with horseshoe-shaped nuclei (so-called "hall-mark" cells), with prominent nucleoli, mostly growing in cohesive-appearing sheets that sometimes cluster within lymph node sinuses are seen, an appearance that can mimic solid metastasis of carcinoma [13]. As in this case, nearly all ALCL express CD30, which could have been targeted by brentuximab vedotin, a CD30-directed antibody. An association of CD30-directed antibody and cyclophosphamide, doxorubicin and prednisone is the treatment of choice in these cases [14].

In conclusion, diffuse pulmonary consolidations in middleaged patients could implied multiple differential diagnosis including from infectious, inflammatory and neoplastic diseases. Clinical and laboratory findings may give false clues and should be interpreted on the basis of a defined pathology. When less-invasive techniques, such as transbronchial needle biopsy and transthoracic biopsy, are not diagnostic, surgical approach is mandatory.

Table 1. Differential diagnosis.

Tuble 1. Differential diagnosis.			
Condition	Risk factors	Radiologic features	Histology
Metastatic solid neoplasia	Smoking historyColo-rectal and kidney cancer, melanoma	Bilateral nodules/masses, peripheral distribution with predilection of lung bases Mediastinal adenopathy Possible: pleural effusion, lymphangitic carcinomatosis	Depending on the primary lesion histology, frequently Necrotic
Granulomatosis with polyangiitis	Unknown, probable genetic predisposition to infective triggers	Scattered uni- or bilateral opacities up to 10 cm of diameter Cavitation with thick and irregular walls	Necrosis Vasculitis Mixed inflammatory infiltrates
Lymphomatoid granulomatosis	EBV infectionB-cell lymphoproliferative diseases	Multiple bilateral nodules, mostly <1 cm along the bronchovascular bundles or interlobular septa Possible: cystic lesions	Polymorphic lymphoid infiltrates, Transmural vascular infiltration by lymphoid cells Focal necrosis
Anaplastic large cell lymphoma	Celiac disease, psoriasis, breast implants	Multiple opacities with speculated appearance Possible: cavitation, mediastinal adenopathy, pleural effusion	"Hallmark" cells: large cells with horseshoe-shaped nuclei

EBV, Epstein-Barr virus.





References

- Fishbein GA, Fishbein MC. Lung vasculitis and alveolar hemorrhage: Pathology. Semin Respir Crit Care Med 2011;32:254-63. doi: 10.1055/s-0031-1279823
- Katzenstein AL, Doxtader E, Narendra S. Lymphomatoid granulomatosis: insights gained over 4 decades. Am J Surg Pathol 2010;34:e35-48. doi: 10.1097/PAS.0b013e3181fd8781
- Cosgrove GP, Scwartz MI. Lymphocytoplasmic infiltrations of the lung. In: interstitial Lung Disease, 5th ed, Scwartz MI, King TE Jr (Eds), People's Medical Publishing Ho use, USA, Hamilton: 2011, p. 1053
- 4. Pittaluga S, Wilson WH, Jaffe ES. World Health Organization Classification of tumours of haematopoietic and lymphoid tissues. IARC press, Lyon: 2008.
- 5. Cadranel J, Wislez M, Antoine M. Primary pulmonary lymphoma. Eur Respir J 2002;20:750–762.
- Yao D, Zhang L, Wu PL, et al. Clinical and misdiagnosed analysis of primary pulmonary lymphoma: a retrospective study. BMC Cancer 2018;18:281.
- Al-Hamadani M, Habermann TM, Cerhan JR, et al. Non-Hodgkin lymphoma subtype distribution, geodemographic patterns, and survival in the US: A longitudinal analysis of the National Cancer Data Base from 1998 to 2011. Am J Hematol 2015;90:790-5. doi: 10.1002/ajh.24086.
- 8. Nguyen KA, Su C, Bai HX, et al. Disease site as a determinant of survival outcome in patients with systemic anaplastic lymphoma kinase positive anaplastic large cell lymphoma with extranodal involvement: an analysis of 1306 cases from the US

- National Cancer Database. Br J Haematol 2018;181:196-204. doi: 10.1111/bjh.15145
- Gascoyne RD, Aoun P, Wu D, et al. Prognostic significance of anaplastic lymphoma kinase (ALK) protein expression in adults with anaplastic large cell lymphoma. Blood 1999;93:3913-21.
- Kim B, Roth C, Chung KC, et al. Anaplastic large cell lymphoma and breast implants: a systematic review. Plast Reconstr Surg 2011;127:2141-50. doi: 10.1097/PRS.0b013e3182172418
- 11. Ekström Smedby K, Vajdic CM, Falster M, et al. Autoimmune disorders and risk of non-Hodgkin lymphoma subtypes: a pooled analysis within the interlymph Consortium. Blood 2008;111:4029-38. doi: 10.1182/blood-2007-10-119974
- Ferreri AJ, Govi S, Pileri SA, Savage KJ. Anaplastic large cell lymphoma, ALK-negative. Crit Rev Oncol Hematol 2013;85:206-15. doi: 10.1016/j.critrevonc.2012.06.004
- Swerdlow SH, Campo E, Pileri SA, et al. The 2016 revision of the World Health Organization classification of lymphoid neoplasms. Blood 2016;127:2375-90. doi: 10.1182/blood-2016-01-643569
- 14. Horwitz S, O'Connor OA, Pro B, et al. Brentuximab vedotin with chemotherapy for CD30-positive peripheral T-cell lymphoma (ECHELON-2): a global, double-blind, randomised, phase 3 trial. Lancet 2019;393:229-240. doi: 10.1016/S0140-6736(18)32984-2
- Erer OF, Erol S, Anar C, et al. Diagnostic yield of EBUS-TBNA for lymphoma and review of the literature. Endosc Ultrasound 2017;6:317-322.
- Lee KH, Lim KY, Suh YJ, et al. Diagnostic accuracy of percutaneous transthoracic needle lung biopsies: A multicenter study. Korean J Radiol 2019;20:1300-10.

